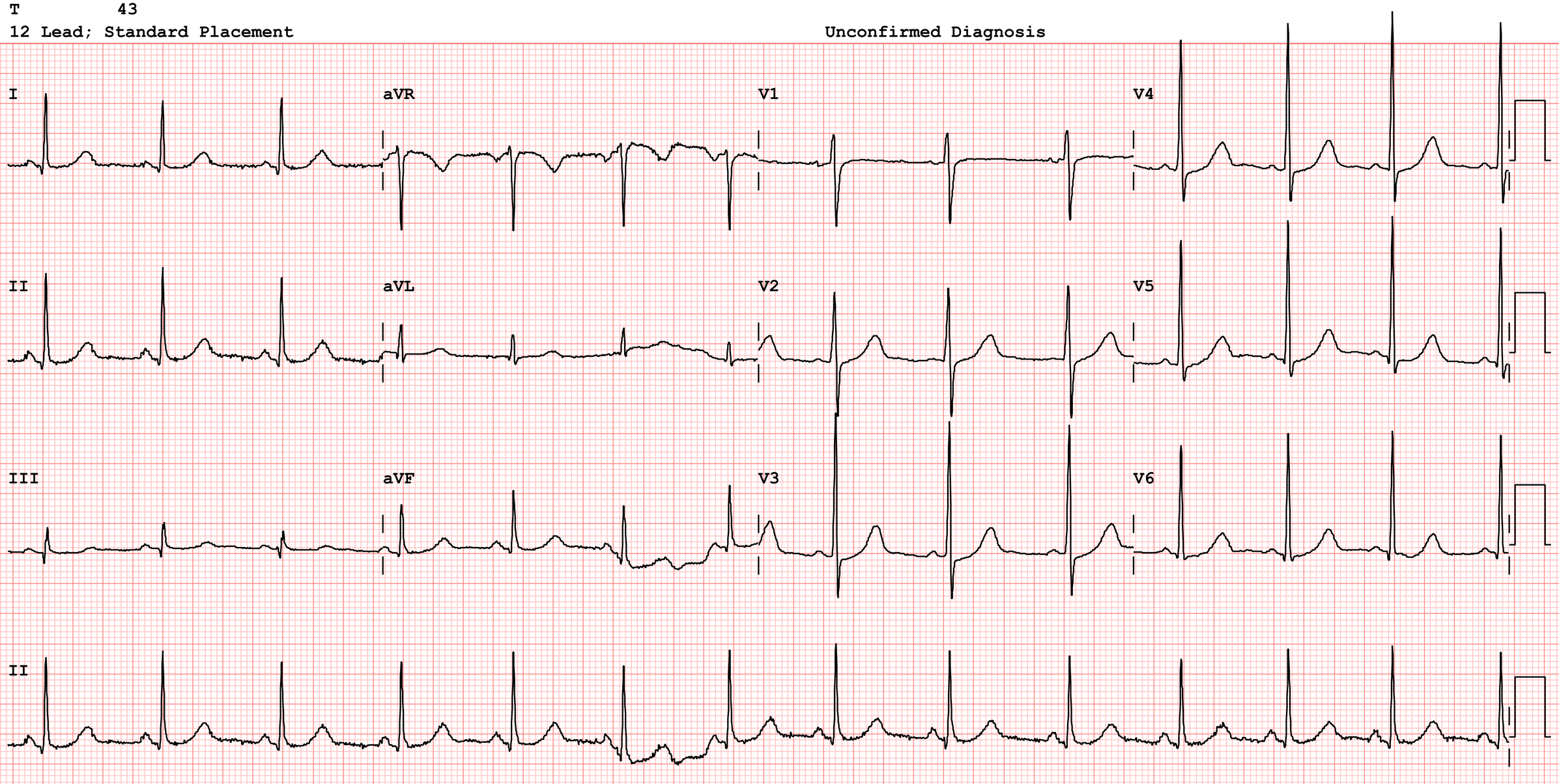
AJMERA SUJATHA 16/09/2020 15:16:10

40 Years Female SRINIVASA HEART CENTRE,HNK,WGL.

Rate	80	. SINUS RHYTHM	normal P axis, V-rate 50- 99
RR	750	. BORDERLINE SHORT PR INTERVAL	PR int <120mS
PR	119	. ABNORMAL R-WAVE PROGRESSION, EARLY TRANSITION	QRS area>0 in V2
QRSD	96	. PROBABLE LEFT VENTRICULAR HYPERTROPHY	multiple LVH criteria
QT	402		
QTcB	464		
QTcF	442		
--AXIS--			
P	59		
QRS	49		
T	43		

- ABNORMAL ECG -

12 Lead; Standard Placement Unconfirmed Diagnosis



Device: Speed: 25 mm/sec Limb: 10 mm/mV Chest: 10.0 mm/mV F 60~ 0.15-150 Hz 100B CL P?